

Fig. 1

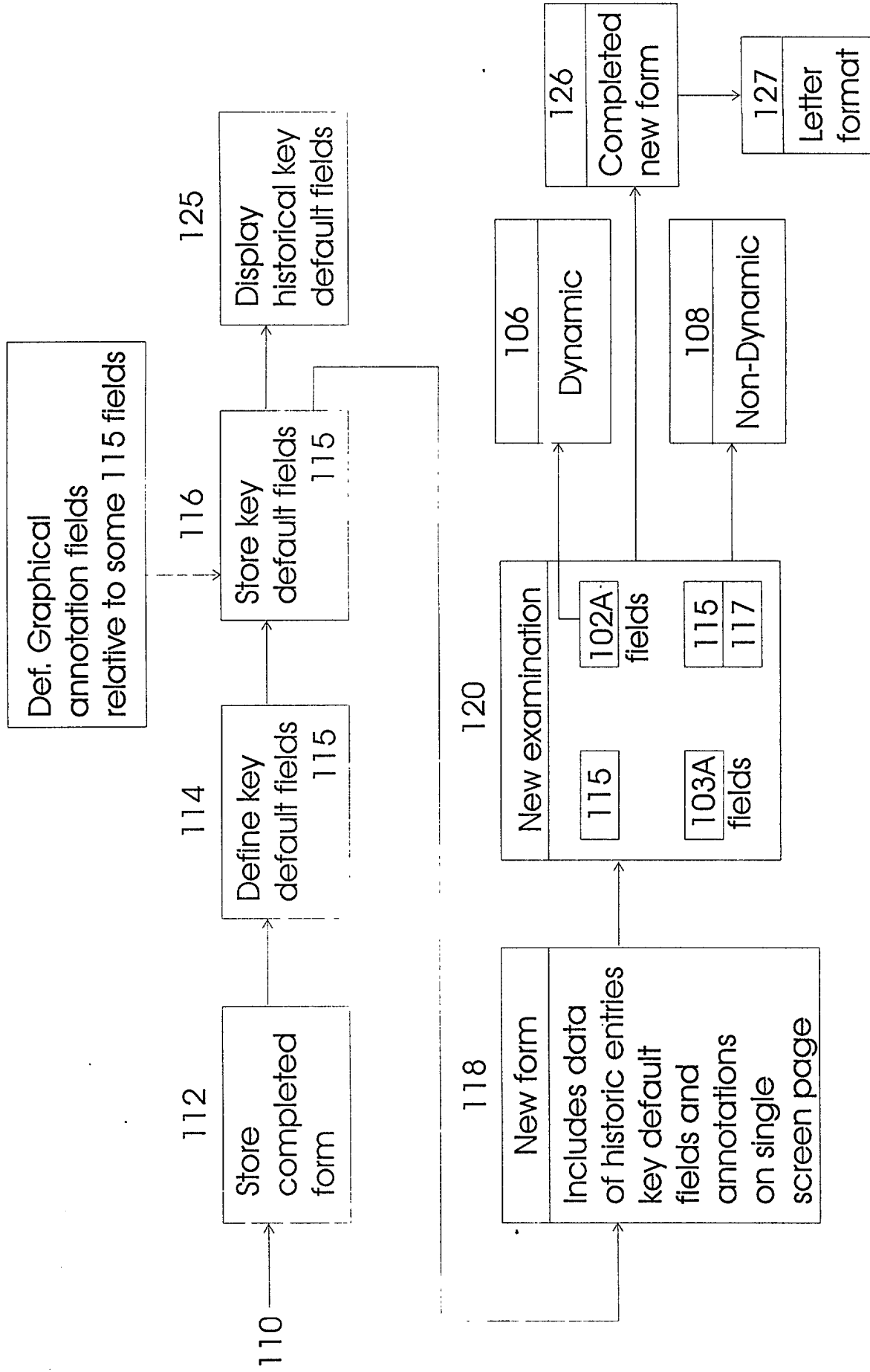

Fig. 2

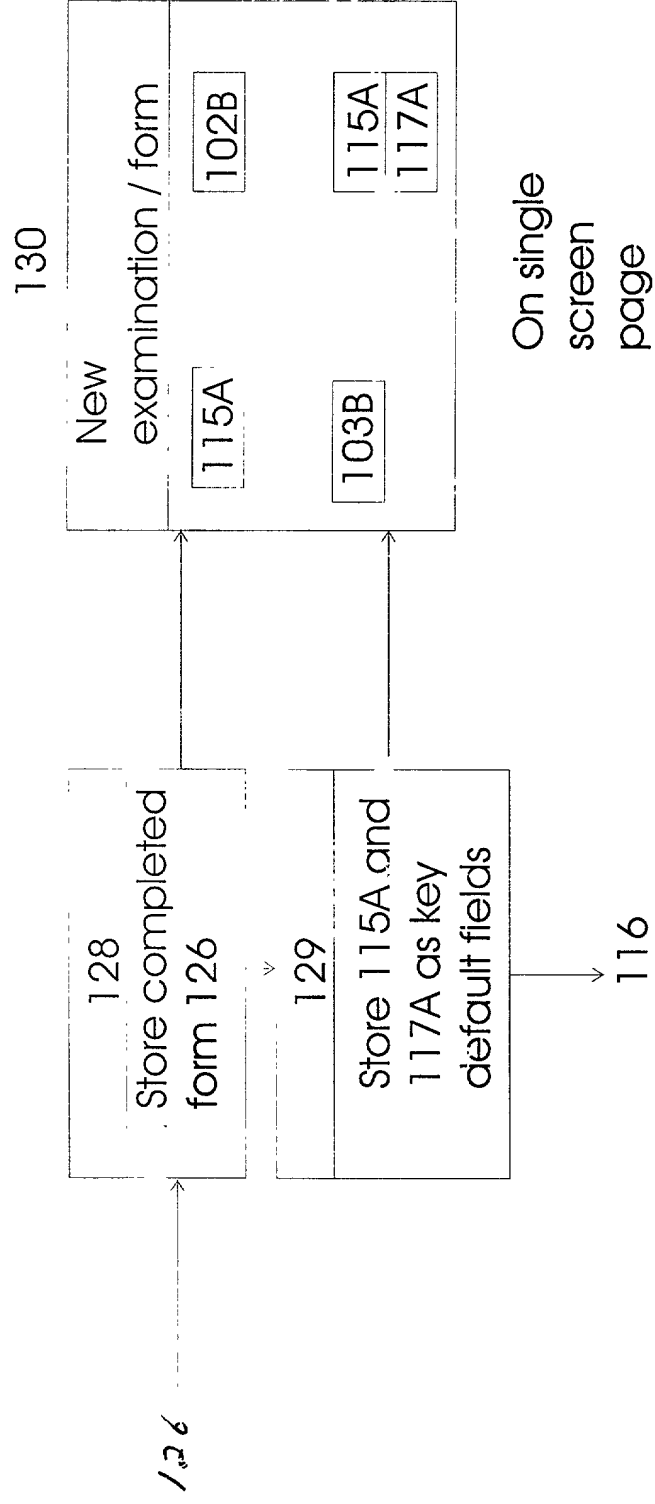

Fig. 3

| | | | |
|--|--|--|--|
| Smith, Bill 01/05/1956 01/04/1997 | | Glasses rechecked: OD 2 day C/D blurred vision reading made worse after several min. | |
| Aphlin Novacaine ASA 05 | | Blurred vision: OS 3 months which is intermittent described as moderate | |
| CA OS since 1981. | | Blurred vision reading headlines made worse after 10 min. with glasses. | |
| No past history of any medical disease. | | Betagan 0.5% OS bid OS bid 4. Iopidine 0.5% OS bid OS. | |
| No significant history of disease. | | Oriented X 3, normal mood and affect. | |
| PERLA PERLA | | Full range of vision Full range of vision | |
| Normal ocular adnexa Normal ocular adnexa | | The disc has normal physiologic cupping. | |
| Quiet without sign of inflammation. | | The posterior retina appears normal. | |
| Clear. | | The retinal vessels appear normal. | |
| Deep and clear. | | Normal color and pigment pattern. | |
| Normal. | | Normal appearance without degeneration. | |
| Clear. | | Vitreous is clear. | |
| OD 11/05 33 OD 23/05 4 | | 373.400 Blepharitis 362.30 Retinal Dystrophy | |

4-11

101

| | | | |
|---|--|--|--|
| SUI, Lee 01/04/1998 01/04/1997 | | Glasses checked: OD 2 day C/O blurred vision reading made worse after several min. Blurred vision: OS 3 months which is intermittent described as moderate Blurred vision: OS 3 months which is intermittent described as moderate | |
| Aspirin Novacaine ASA No past history of any medical disease. Patient does not relate any problems. No significant history of disease. | | Complaint: Blurred vision: Burning eyes: Itching eyes: Lump on eyelid: Painful eye: Red Eye: Watery eye: | |
| CA: OS since 1981. No past history of any medical disease. Patient does not relate any problems. No significant history of disease. | | 102.1 102.2 103.1 103.2 | |
| Normal ocular adnexa Quiet without sign of inflammation. Clear. Deep and clear. Normal. Clear. | | The disc has normal physiologic cupping. The posterior retina appears normal. The retinal vessels appear normal. Normal color and pigment pattern. Normal appearance without degeneration. Vitreous is clear. | |
| OD 11/05 IG 14 OD 47/05 44 OD 04 07:22AM 107:22AM | | 107 106.1 107 106.1 | |

FIG. 5

[illegible]

59

[illegible]

103.2

101 **FIG. 7**

| | | | |
|--|--|---|--|
| Patient Name: Sdl, Lee Age: 55 Sex: M Race: White Date of Birth: 1901 Date of Exam: 07/22/68 Time of Exam: 07:22AM Referring Physician: Dr. J. J. Perrla Address: 1000 1st St. N. W. City: Seattle, WA State: WA Zip: 98101 | | Chief Complaint: Normal ocular adnexa History: Normal ocular adnexa Physical Exam: Normal ocular adnexa Diagnosis: Normal ocular adnexa Treatment: Normal ocular adnexa Prognosis: Normal ocular adnexa Follow-up: Normal ocular adnexa Remarks: Normal ocular adnexa Signature: Dr. J. J. Perrla Date: 07/22/68 Time: 07:22AM Location: 07:22AM Initials: 07:22AM | |
|--|--|---|--|

| | |
|---|---|
| Vision: 20/20 Color: Blue Field: 7.62 mm Reflex: 1.25 Pupils: 3.12 IOP: 196 Cornea: 0.11 mm Lens: 1.25 Vitreous: 1.25 Retina: 1.25 Optic Nerve: 1.25 Ocular Adnexa: 1.25 Systemic: 1.25 General: 1.25 Comments: 1.25 Signature: 1.25 Date: 1.25 Time: 1.25 Location: 1.25 Initials: 1.25 | Vision: 20/20 Color: Blue Field: 7.62 mm Reflex: 1.25 Pupils: 3.12 IOP: 196 Cornea: 0.11 mm Lens: 1.25 Vitreous: 1.25 Retina: 1.25 Optic Nerve: 1.25 Ocular Adnexa: 1.25 Systemic: 1.25 General: 1.25 Comments: 1.25 Signature: 1.25 Date: 1.25 Time: 1.25 Location: 1.25 Initials: 1.25 |
|---|---|

| | |
|---|---|
| Vision: 20/20 Color: Blue Field: 7.62 mm Reflex: 1.25 Pupils: 3.12 IOP: 196 Cornea: 0.11 mm Lens: 1.25 Vitreous: 1.25 Retina: 1.25 Optic Nerve: 1.25 Ocular Adnexa: 1.25 Systemic: 1.25 General: 1.25 Comments: 1.25 Signature: 1.25 Date: 1.25 Time: 1.25 Location: 1.25 Initials: 1.25 | Vision: 20/20 Color: Blue Field: 7.62 mm Reflex: 1.25 Pupils: 3.12 IOP: 196 Cornea: 0.11 mm Lens: 1.25 Vitreous: 1.25 Retina: 1.25 Optic Nerve: 1.25 Ocular Adnexa: 1.25 Systemic: 1.25 General: 1.25 Comments: 1.25 Signature: 1.25 Date: 1.25 Time: 1.25 Location: 1.25 Initials: 1.25 |
|---|---|

| | |
|---|---|
| Vision: 20/20 Color: Blue Field: 7.62 mm Reflex: 1.25 Pupils: 3.12 IOP: 196 Cornea: 0.11 mm Lens: 1.25 Vitreous: 1.25 Retina: 1.25 Optic Nerve: 1.25 Ocular Adnexa: 1.25 Systemic: 1.25 General: 1.25 Comments: 1.25 Signature: 1.25 Date: 1.25 Time: 1.25 Location: 1.25 Initials: 1.25 | Vision: 20/20 Color: Blue Field: 7.62 mm Reflex: 1.25 Pupils: 3.12 IOP: 196 Cornea: 0.11 mm Lens: 1.25 Vitreous: 1.25 Retina: 1.25 Optic Nerve: 1.25 Ocular Adnexa: 1.25 Systemic: 1.25 General: 1.25 Comments: 1.25 Signature: 1.25 Date: 1.25 Time: 1.25 Location: 1.25 Initials: 1.25 |
|---|---|

FIG. 8

[illegible]

07-15-17